


PATIENT PRESENTING CLINICAL SIGNS

Lily Pinczewski

History: Weight loss.

SPECIES

Physical Examination: N/A.

Canine

Urinalysis: N/A.

BREED

CBC: Normal.

French Bulldog

Serum Biochemistry: Normal.

Radiographic Findings: Possible cranial abdominal mass.

SEX

FS

Age

7 years

ULTRASONOGRAPHIC EXAMINATION OF THE ABDOMEN
Urinary System

Small urinary bladder with a normal thickness and appearance of the wall. Normal anechoic urine with no sediment or uroliths evident.

WEIGHT

9 kg

Normal trigone area, proximal urethra, and iliac blood vessels.

Normal iliac lymph nodes (0.7 cm) Ureters not visualized.

INTERPRETED BY

 Remo Lobetti, BVSc,
 MMedVet (Med), PhD,
 Dipl. ECVIM

Normal renal size (left 4.3 cm, right 4.4 cm), echogenic appearance, cortico-medullary differentiation, pelvis, and capsule.

Reproductive System

N/A.

IMAGING PERFORMED BY

Dr Gira

Adrenal Glands

Normal shape, echogenic appearance, position, and size. Left 0.42/0.65 cm, right 0.66/0.65 cm.

HOSPITAL NAME

 Resolution Veterinary
 Ultrasound

Spleen

Normal size and echogenic appearance. Smooth homogenous parenchyma, regular curvilinear capsule, and normal vasculature. Large mottled echogenic cavitory mass in the head of the spleen with distortion of the overlying capsule.

REFERRING VET

 Dr Gira - Sabadilla
 Animal Clinic

Liver

Normal size, echogenic appearance, portal markings, and regular curvilinear capsule. No nodules or masses evident. Full gall bladder containing moderate amount of floating hyperechogenic sediment. Normal thickness and appearance of the gall bladder wall. Normal bile duct.

INVOICE

303606

Gastrointestinal
DATE

11/29/22

Normal appearance of the stomach, duodenum, small intestine, ileo-cecal junction, and colon with no loss of layering, normal wall thickness and peristaltic activity, and no distension of the lumen.



PATIENT *Pancreas*

Lily Pinczewski Normal size (right 1.2 cm) and echogenic appearance. Regular capsule. Normal echogenic appearance of the mesentery and fat surrounding the pancreas.

SPECIES *Free Abdomen*

Canine Normal mesenteric lymph nodes (0.5 m).
No ascites.

BREED Normal size of portal vein and caudal vena cava.

French Bulldog

ULTRASONOGRAPHIC FINDINGS

SEX Primary Findings:

- Splenic mass.

Age Secondary Findings:

- Gall bladder sediment.

WEIGHT

9 kg

INTERPRETATION OF THE FINDINGS & FURTHER RECOMMENDATIONS

The most likely etiology for the splenic mass would be neoplasia with granulomatous disease, a less likely differential diagnosis.

Further assessment would be 3-view thoracic radiographs and echocardiography and if negative for metastatic disease, then splenectomy.

Specific therapy would be laparotomy, which would be both diagnostic and therapeutic.

INTERPRETED BY

Remo Lobetti, BVSc,
MMedVet (Med), PhD,
Dipl. ECVIM

IMAGING PERFORMED BY

Dr Gira

HOSPITAL NAME

Resolution Veterinary
Ultrasound

REFERRING VET

Dr Gira – Sabadilla
Animal Clinic

INVOICE

303606

DATE

11/29/22



PATIENT

Lily Pinczewski

SPECIES

Canine

BREED

French Bulldog

SEX

FS

Age

7 years

WEIGHT

9 kg

INTERPRETED BY

Remo Lobetti, BVSc,
MMedVet (Med), PhD,
Dipl. ECVIM

IMAGING PERFORMED BY

Dr Gira

HOSPITAL NAME

Resolution Veterinary
Ultrasound

REFERRING VET

Dr Gira – Sabadilla
Animal Clinic

INVOICE

303606

DATE

11/29/22

IMAGES

Spleen



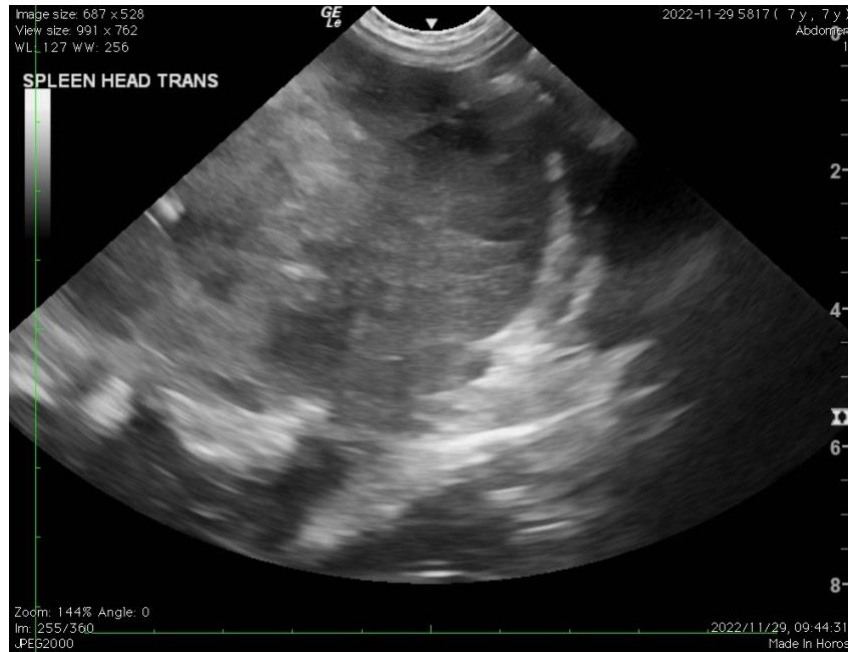

The information and recommendations provided are based on the images presented by the referring veterinarian. No evaluation can be communicated regarding pathology that was not visible in the image/video clips provided.

Thank you for this referral. If the clinical or image interpretation does not parallel your findings or if I can be of any further assistance, please contact me.

Remo Lobetti, BVSc, MMedVet (Med), PhD, Dipl. ECVIM (Internal Medicine)
rlobetti@mweb.co.za